

Vascular sheathing in idiopathic retinal vasculitis

Category(ies): Retina, Uveitis

Contributor: [Jesse Vislisel, MD](#)

Photographer: Toni Venckus, CRA



Vasculitis. At the time of these photographs, the patient had active vasculitis in the right eye while the left was inactive. He has prominent vascular sheathing and scattered retinal pigmented epithelium (RPE) changes. The fluorescein angiogram shows scattered leakage in the right eye and window defects in the area of RPE atrophy in the left eye.

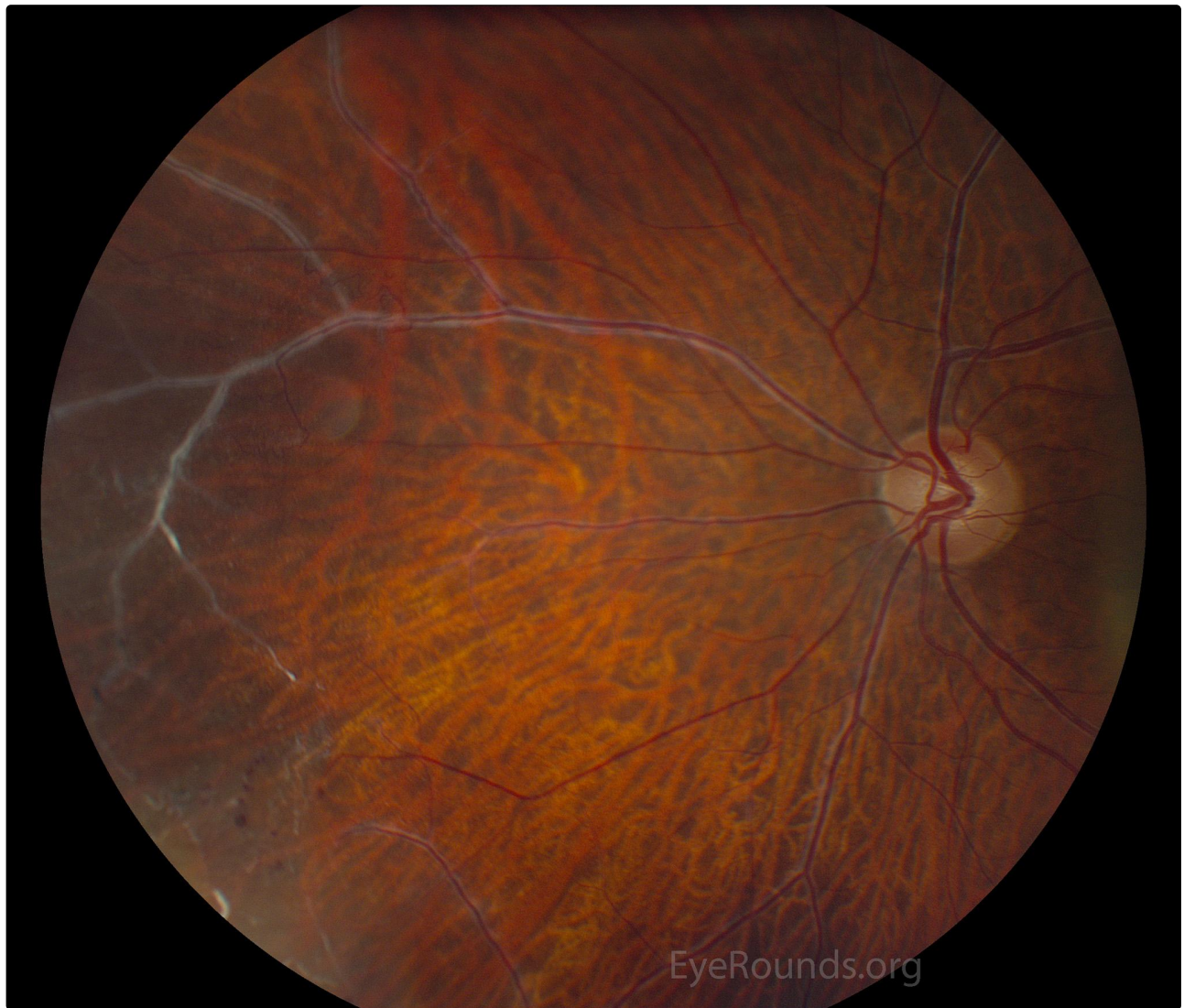

EyeRounds.org

Right Eye

 Enlarge

 Download

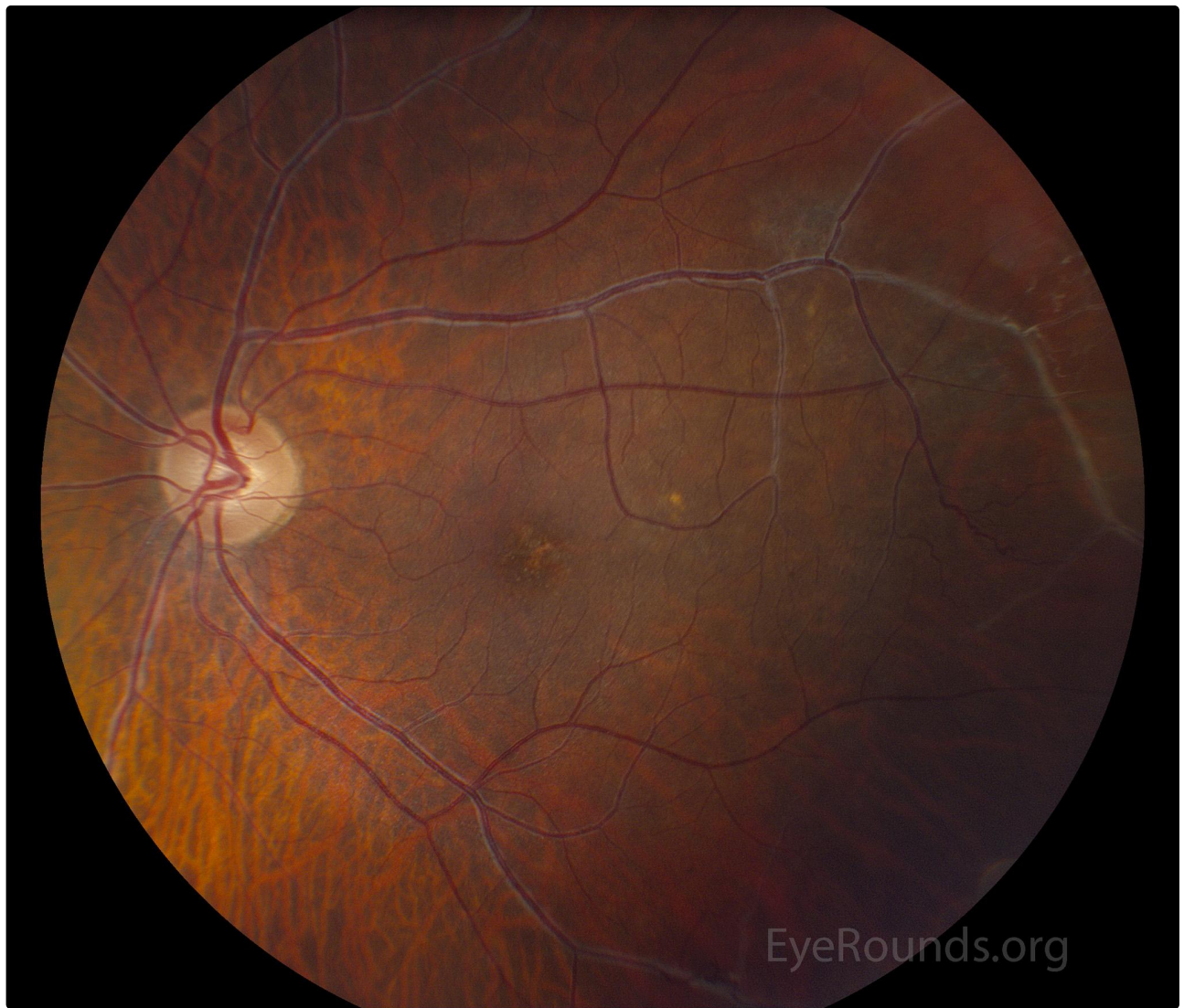

Left Eye

[Enlarge](#)

[Download](#)





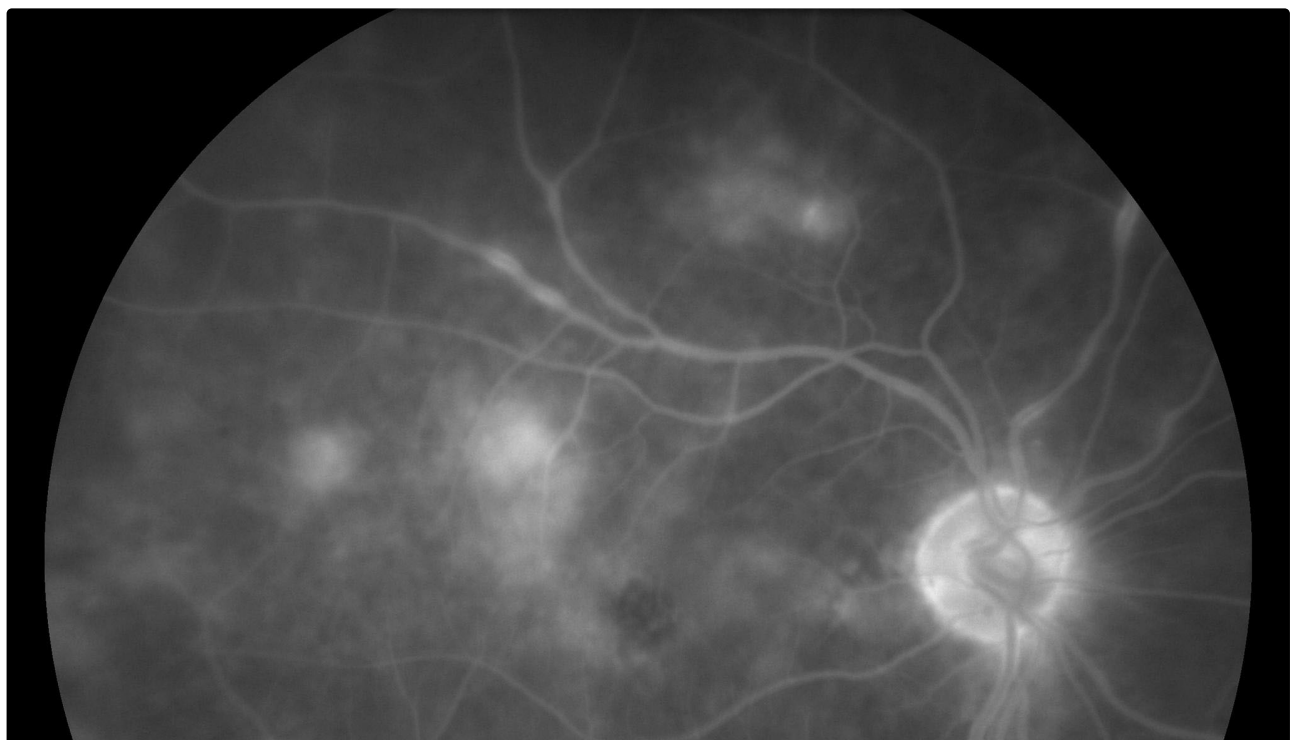

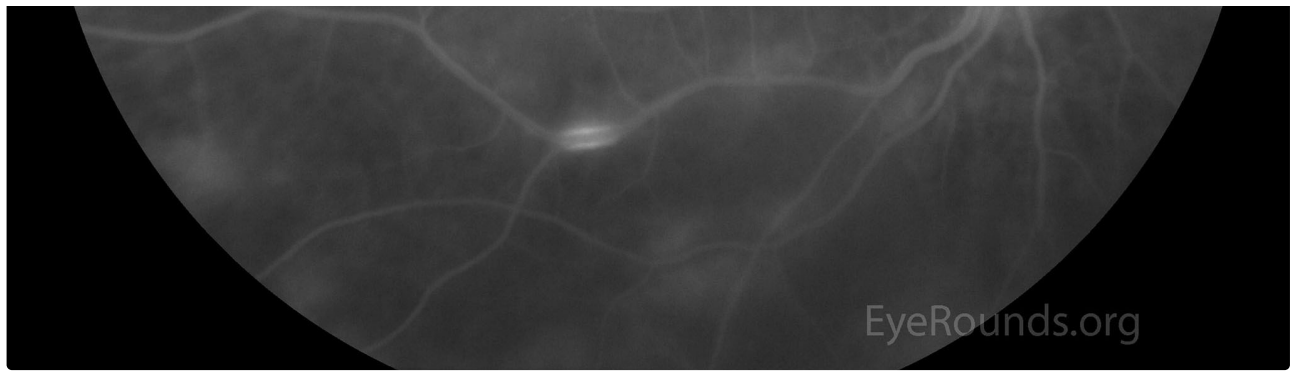

Right Eye

 Enlarge

 Download



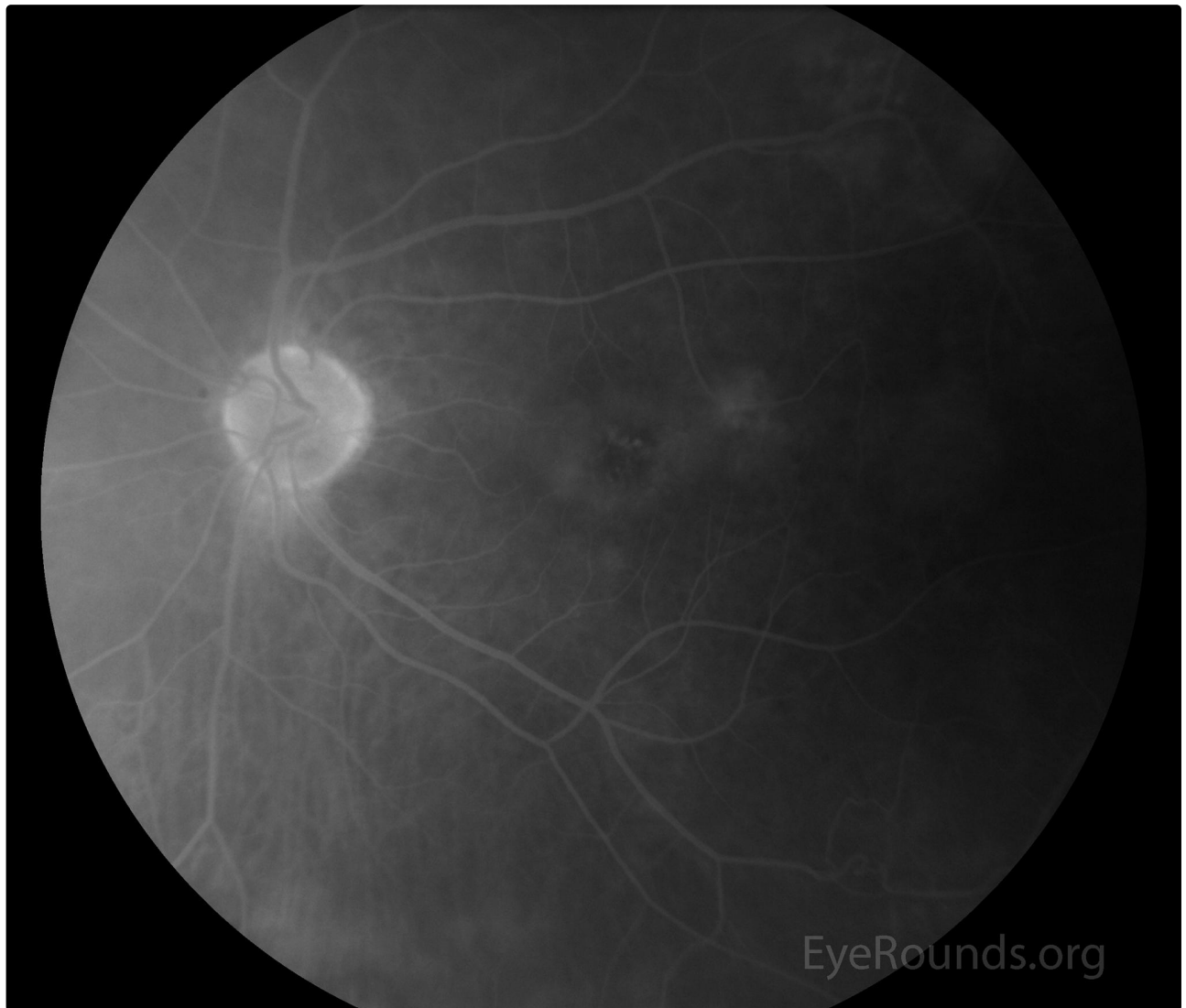

Left Eye

 Enlarge

 Download





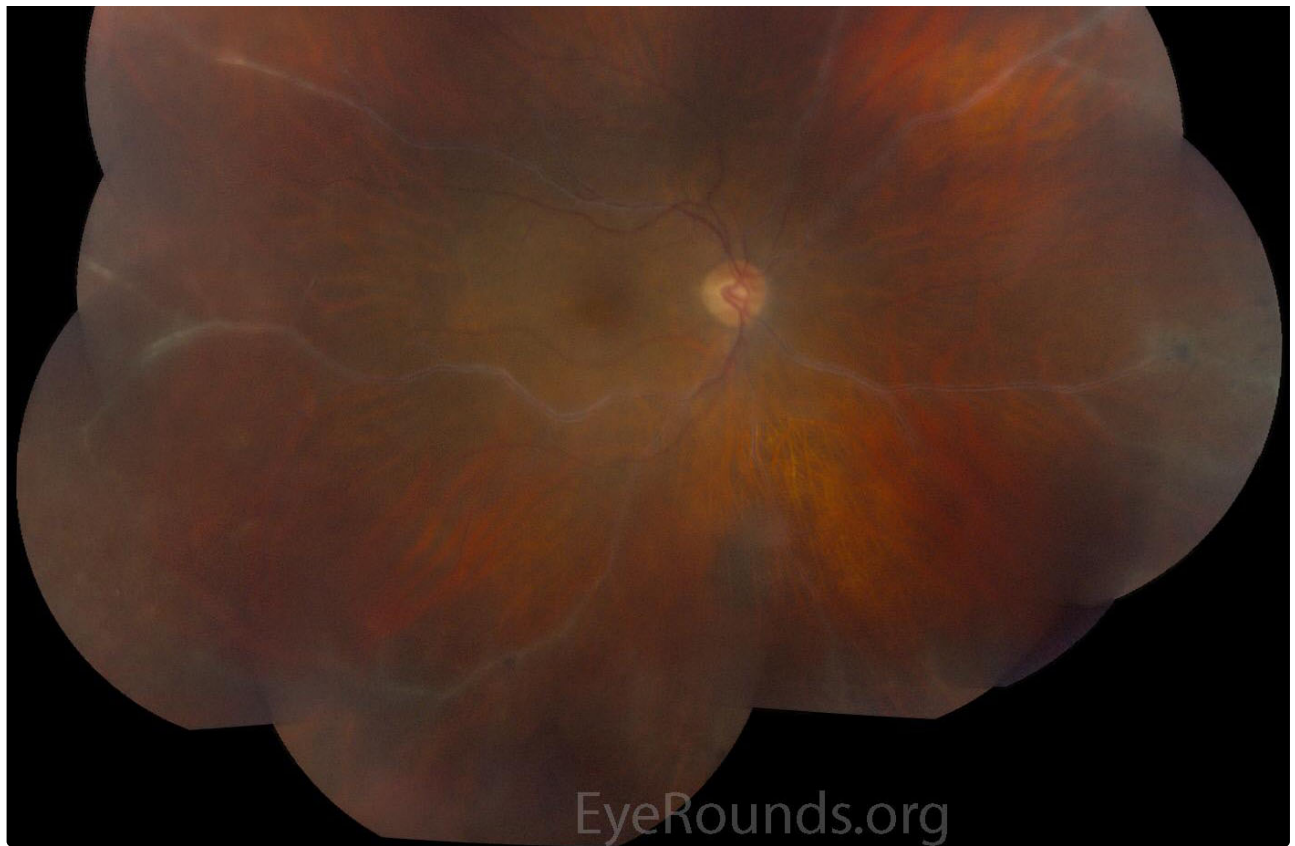

Right Eye

[Enlarge](#)

[Download](#)



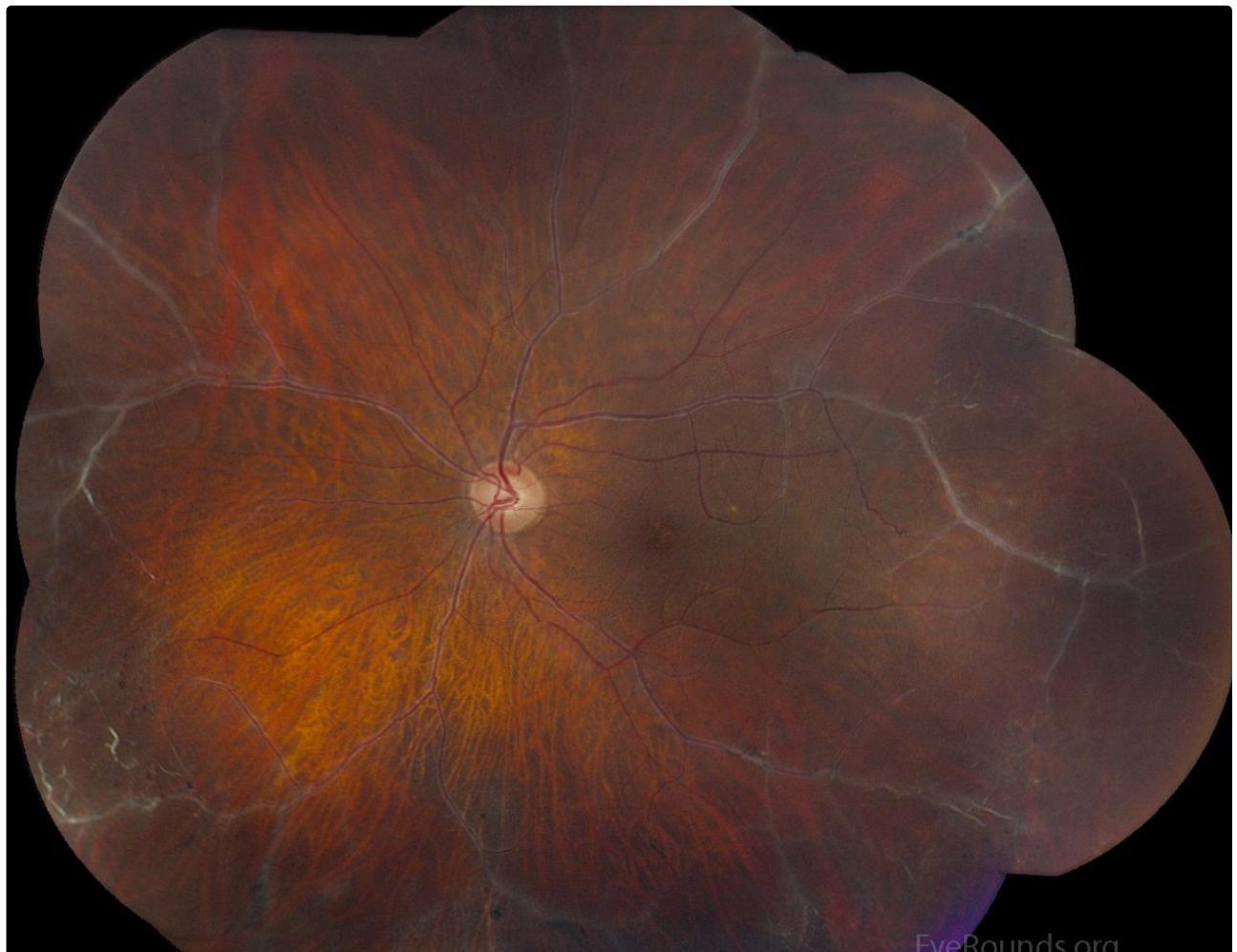

Left Eye

 Enlarge

 Download

Image Permissions:



Ophthalmic Atlas Images by [EyeRounds.org](https://www.eyerounds.org), [The University of Iowa](https://www.theuniversityofiowa.edu) are licensed under a [Creative Commons Attribution-NonCommercial-NoDerivs 3.0 Unported License](https://creativecommons.org/licenses/by-nc-nd/3.0/).

Address

University of Iowa
Roy J. and Lucille A. Carver College
of Medicine
Department of Ophthalmology and
Visual Sciences
200 Hawkins Drive
Iowa City, IA 52242

[Support Us](#)

Legal

Copyright © 2019 The University of
Iowa. All Rights Reserved
[Report an issue with this page](#)
[Web Privacy Policy](#) |
[Nondiscrimination Statement](#)

Related Links

[Cataract Surgery for Greenhorns](#)
[EyeTransillumination](#)
[Gonioscopy.org](https://www.gonioscopy.org)
[Iowa Glaucoma Curriculum](#)
[Iowa Wet Lab](#)
[Patient Information](#)
[Stone Rounds](#)
[The Best Hits Bookshelf](#)

EyeRounds Social Media

Follow



Receive notification of new cases,
[sign up here](#)
[Contact Us](#)
[Submit a Suggestion](#)